

Fig. 1

Prefrontal Area

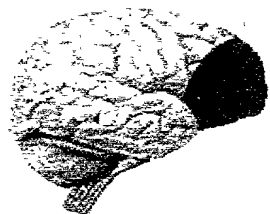

Fig. 2a

Frontal Lobe



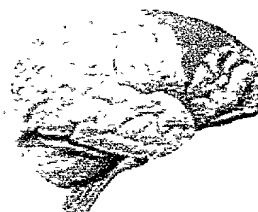

Fig. 2b

Sensorimotor



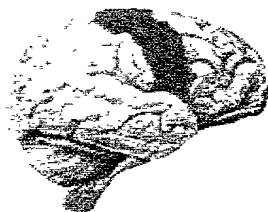

Fig. 2c

Parietal Lobe



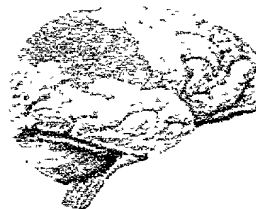

Fig. 2d

Occipital Lobe

Fig. 2e

Temporal Lobe

Fig. 2f



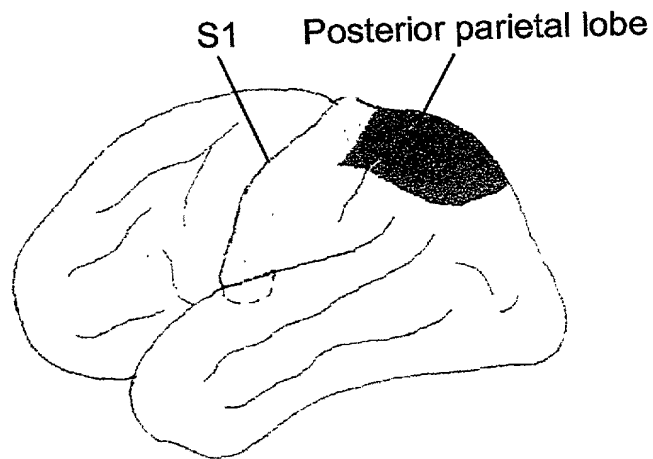

Origin of tract

Fig. 3a



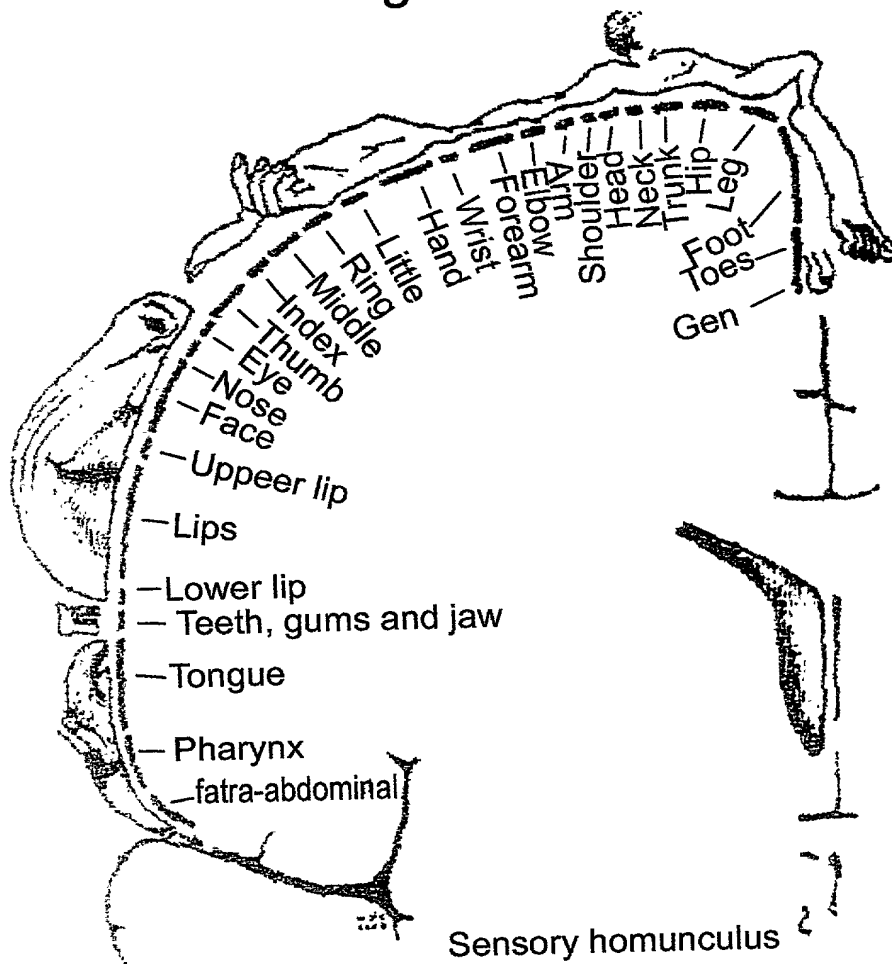

Sensory homunculus

Fig. 3b



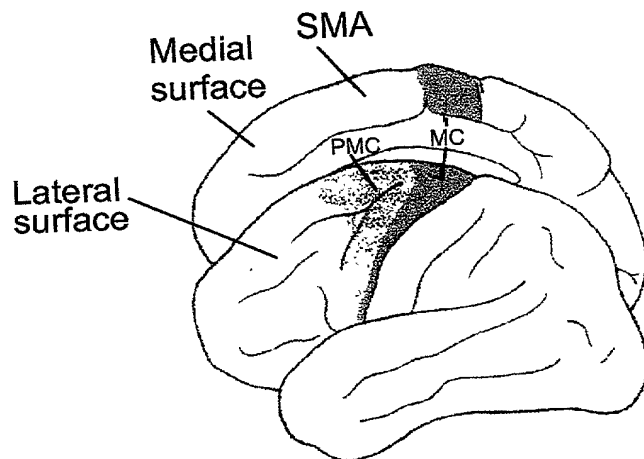

Origin of corticospinal tract

Fig. 4a



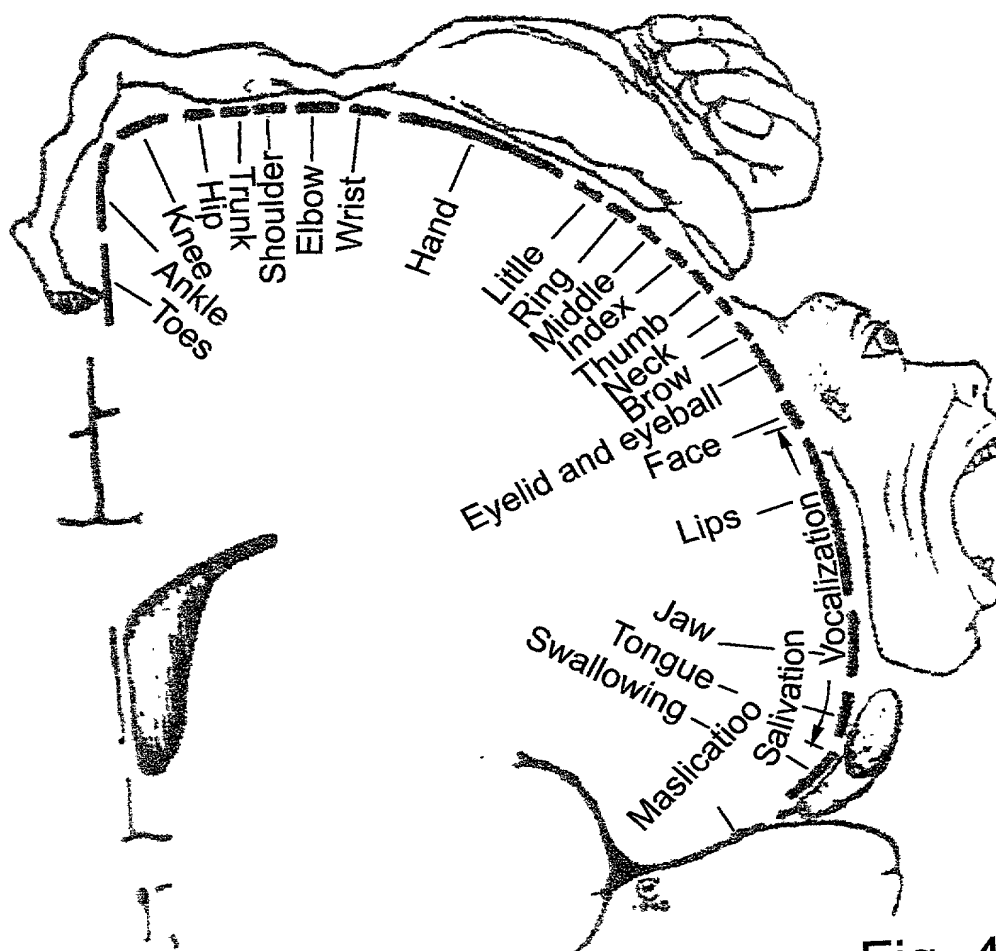

Motor homunculus

Fig. 4b

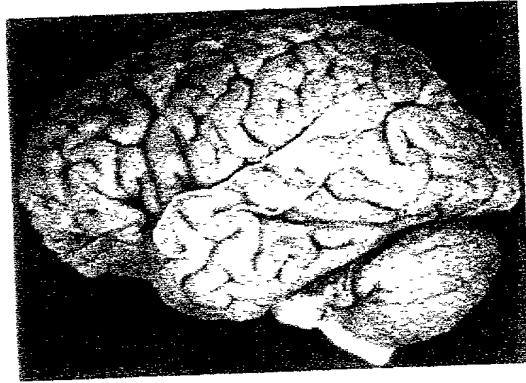

Fig. 5

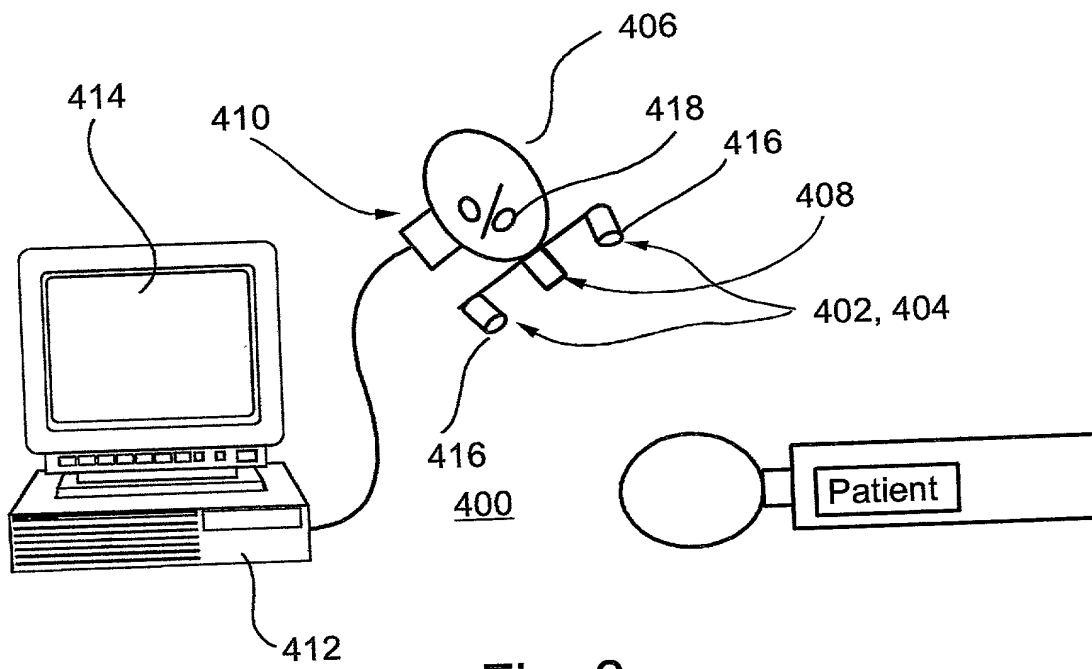

Fig. 6



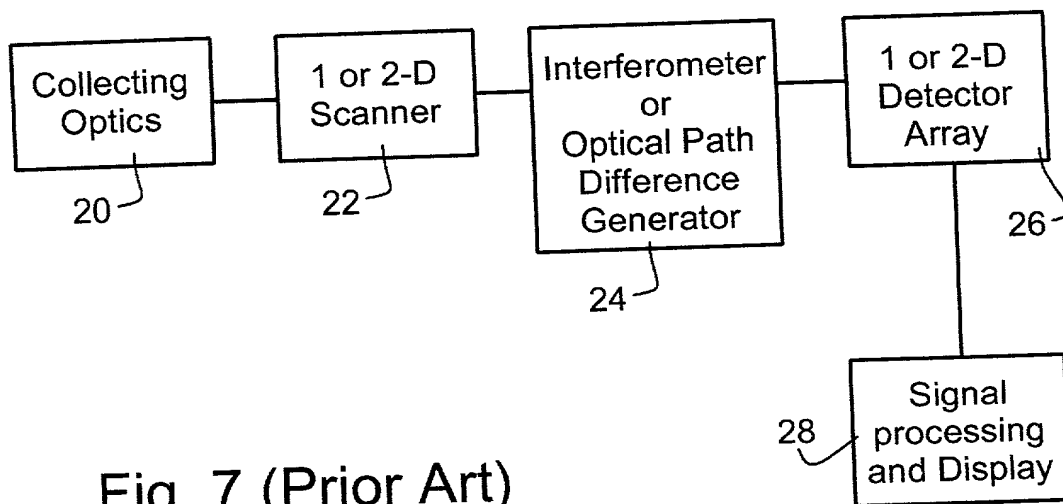

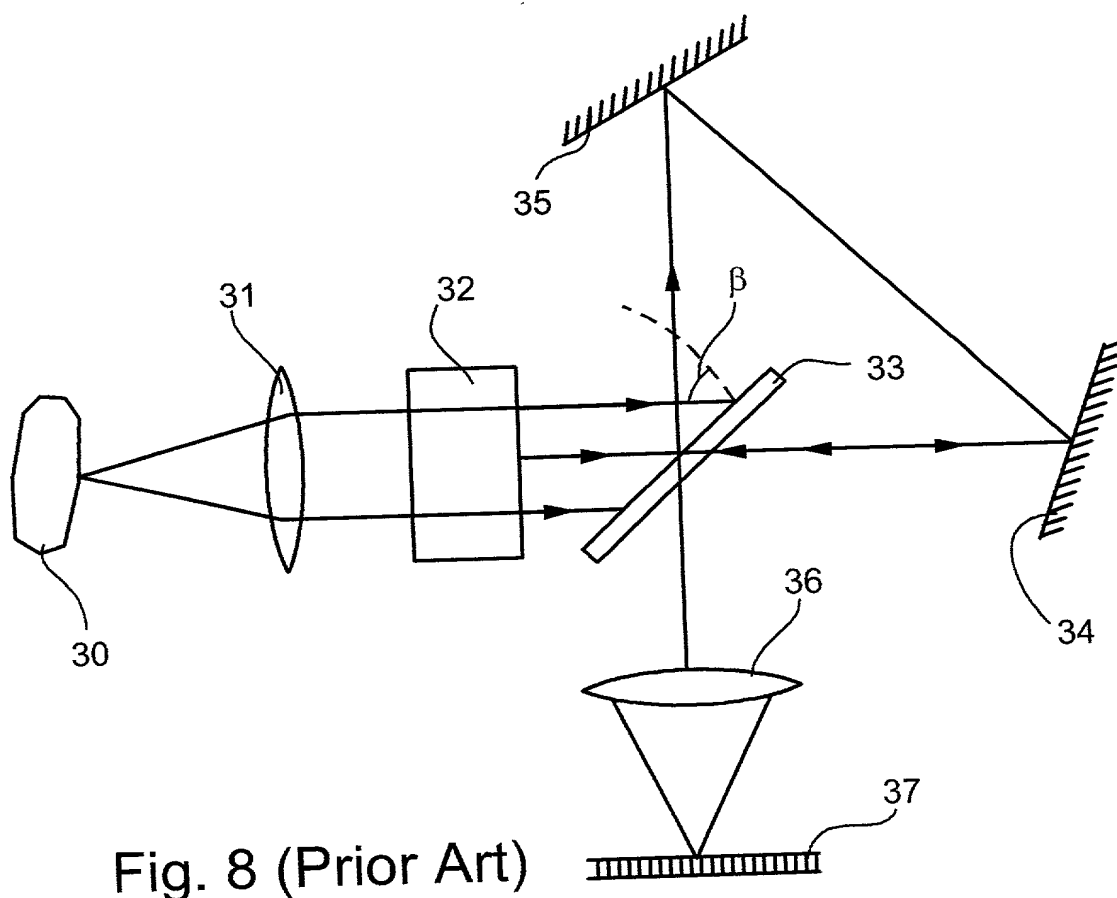

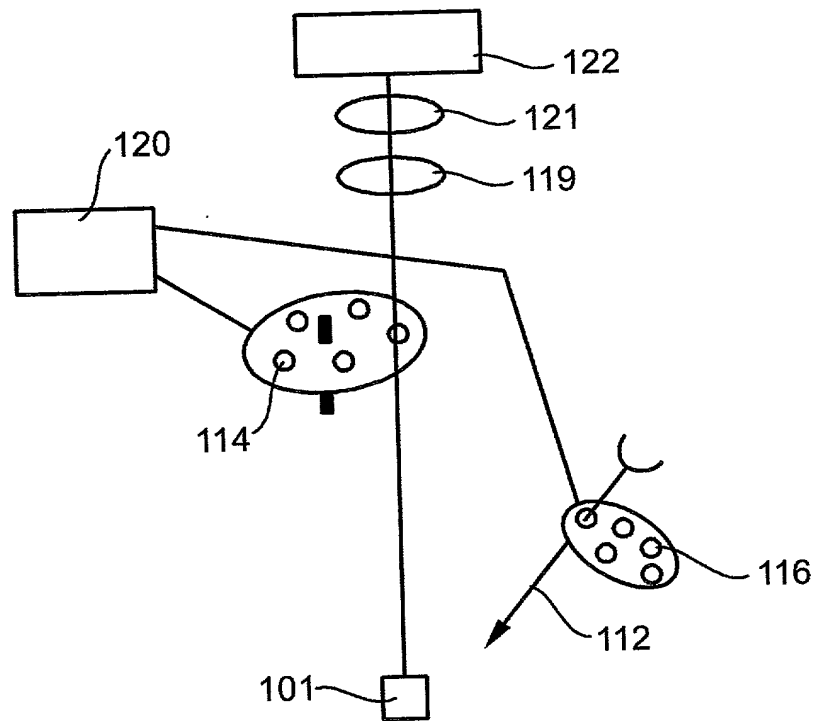

Fig. 9



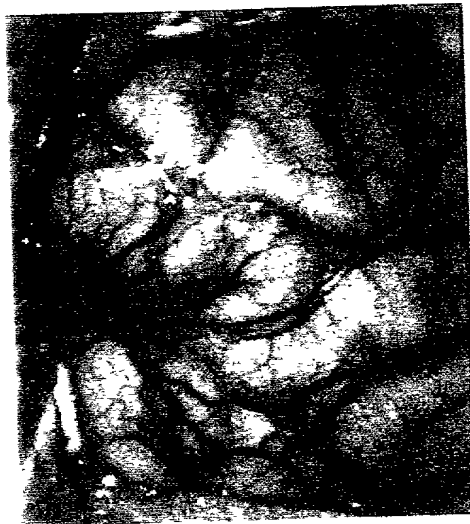

Fig. 10

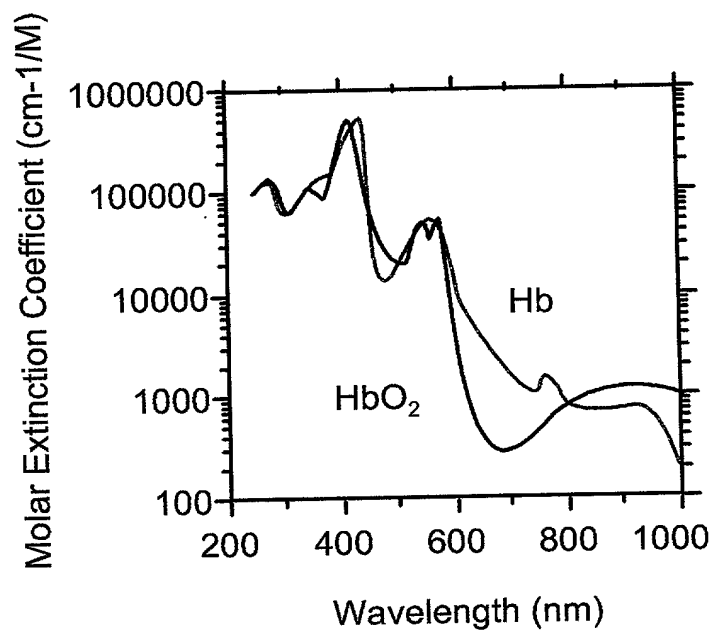

Fig. 11

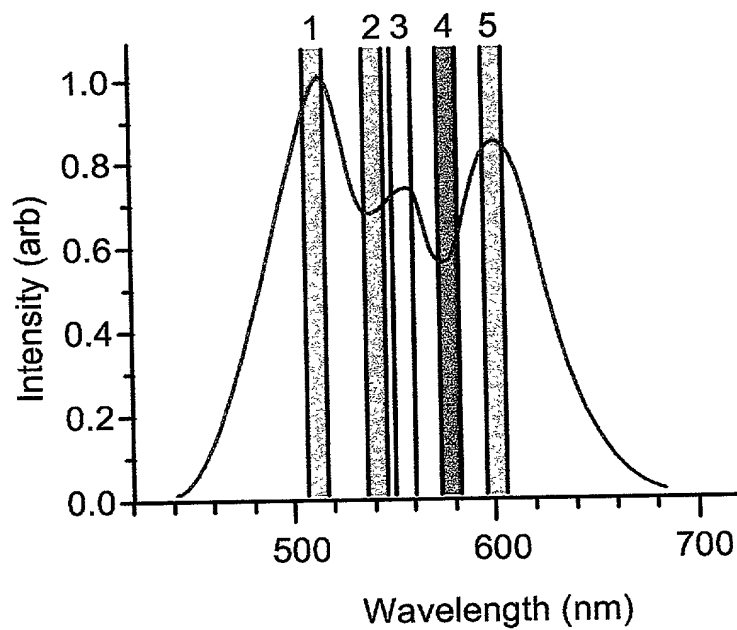

Fig. 12

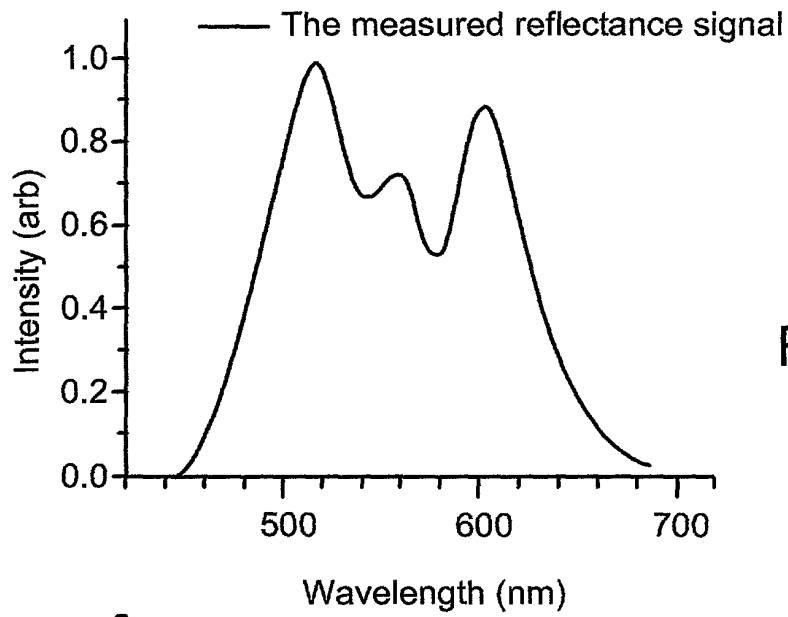

Fig. 13a

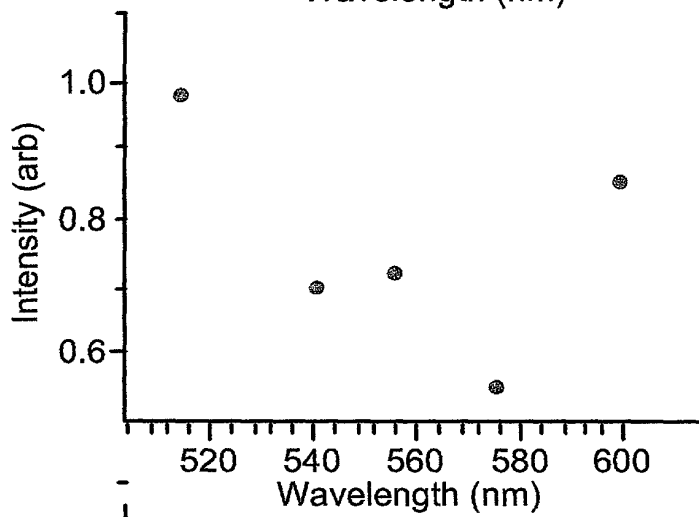

Fig. 13b

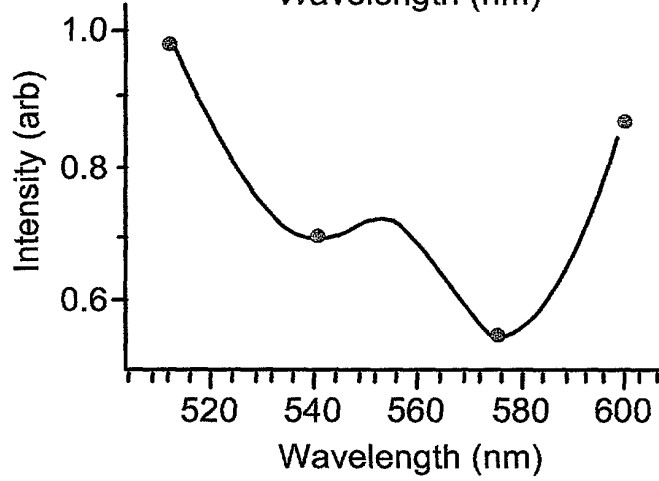

Fig. 13c



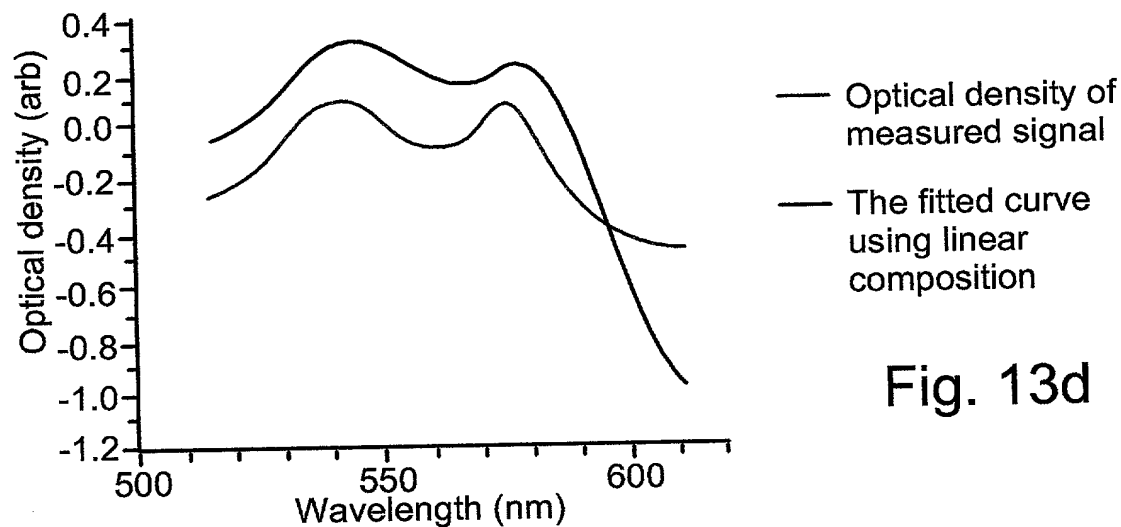

Fig. 13d

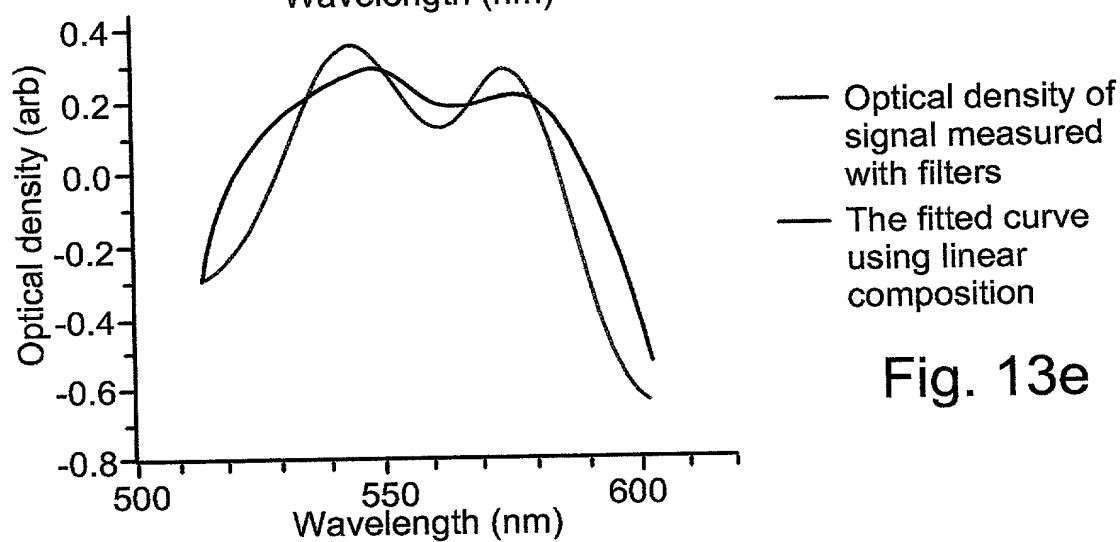

Fig. 13e

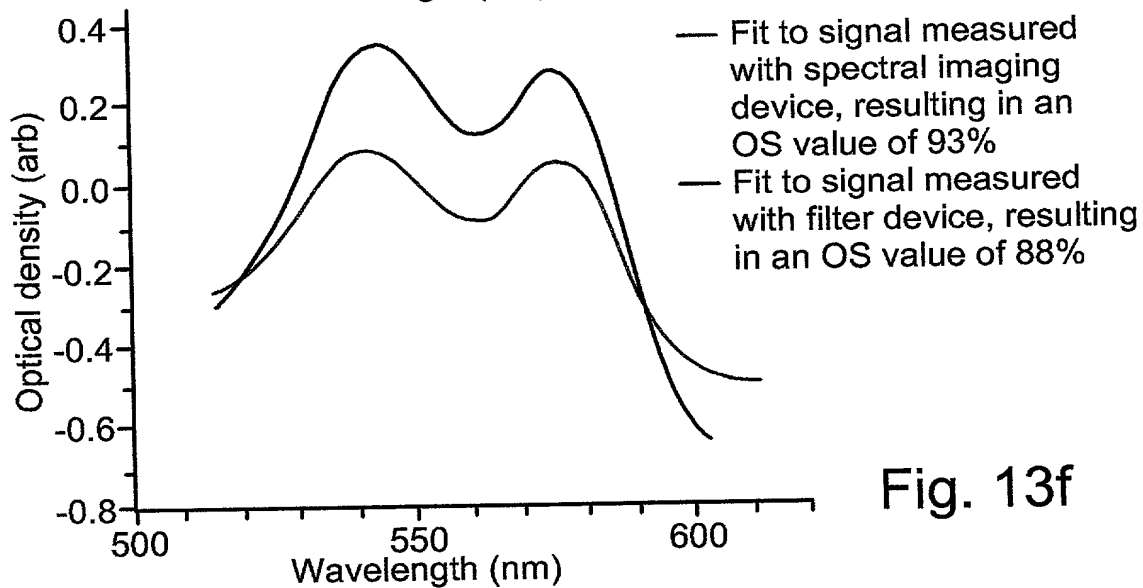

Fig. 13f

Fig. 14



Fig. 15



Fig. 16

Fig. 17



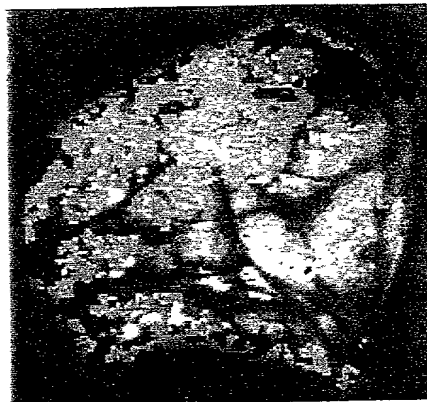

Fig. 18

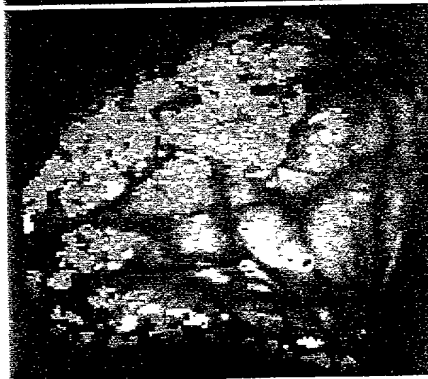

Fig. 19

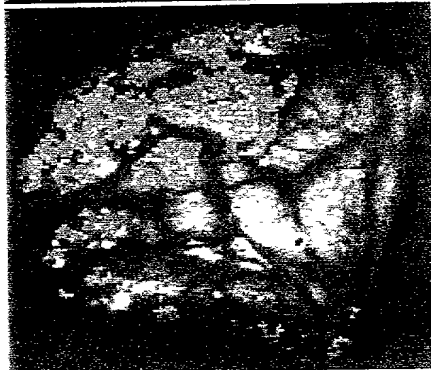

Fig. 20



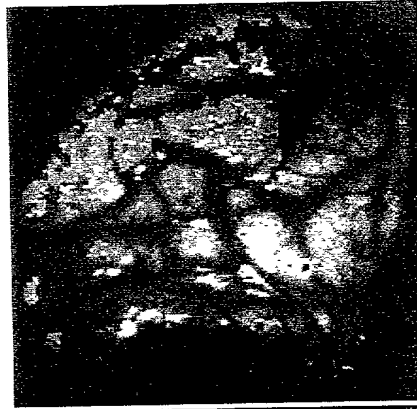

Fig. 21

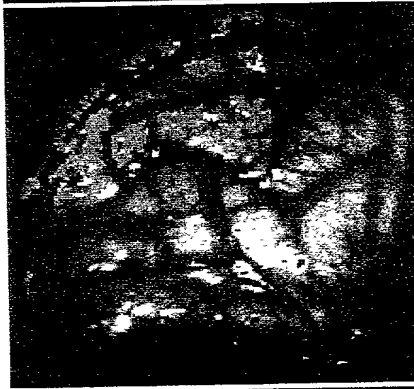

Fig. 22



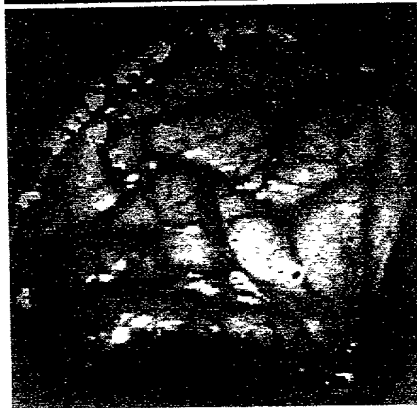

Fig. 23

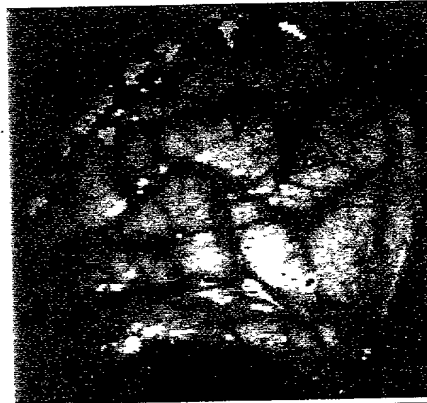

Fig. 24



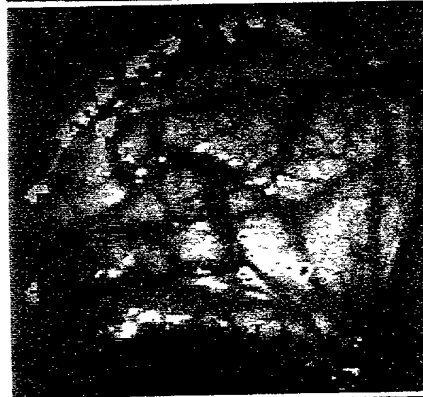

Fig. 25



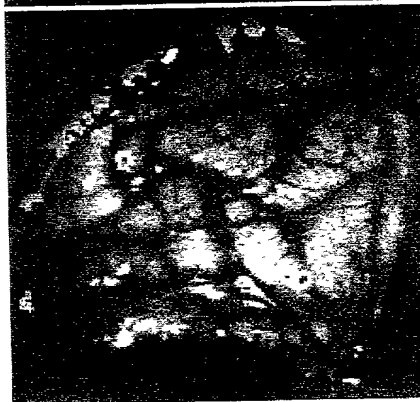

Fig. 26



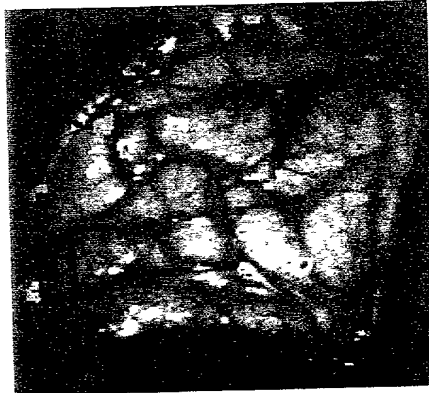

Fig. 27



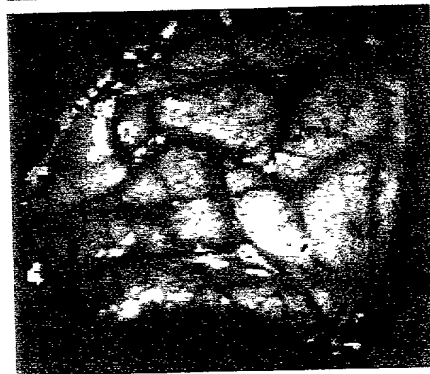

Fig. 28



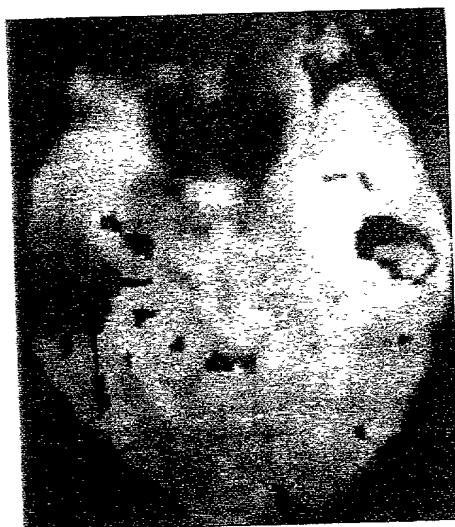

Fig. 29

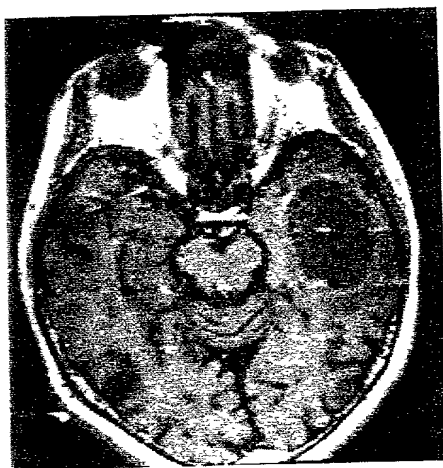

Fig. 30





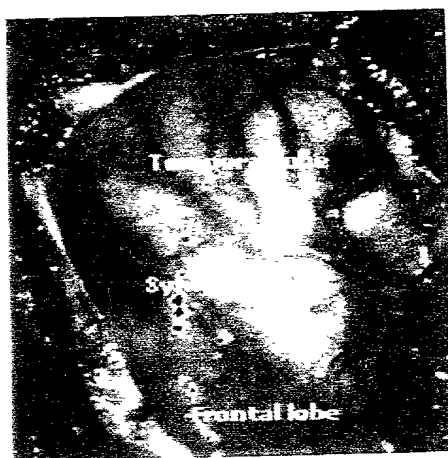

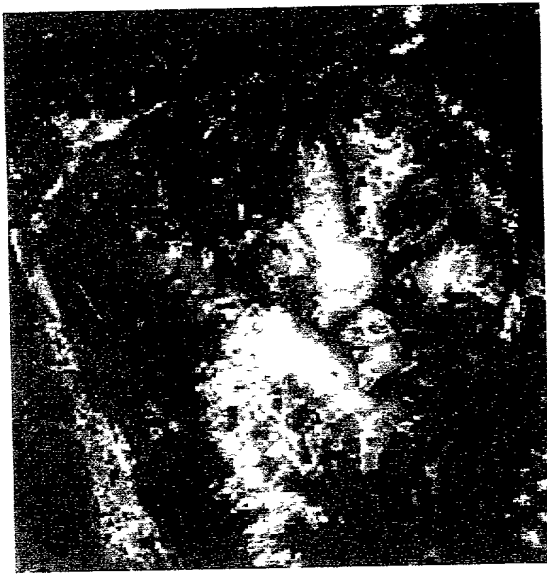

Fig. 31



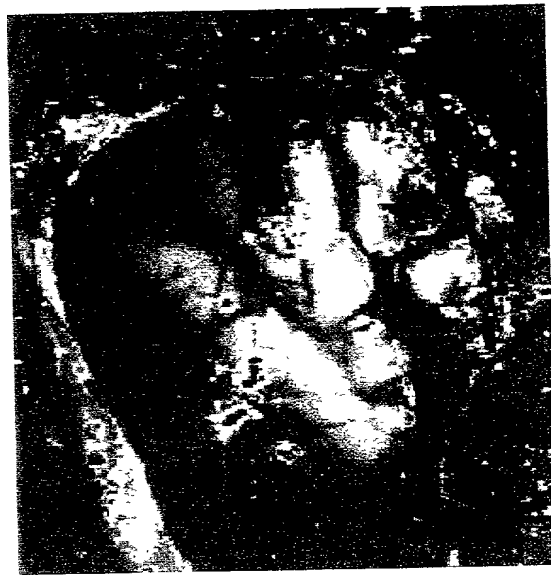

Fig. 32

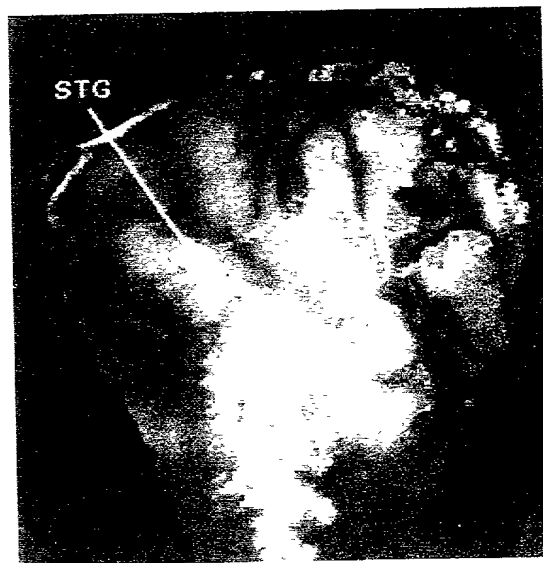

Fig. 33



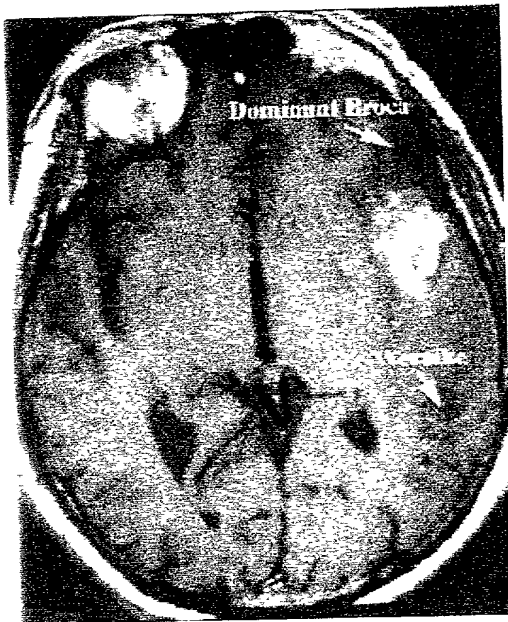

Fig. 34



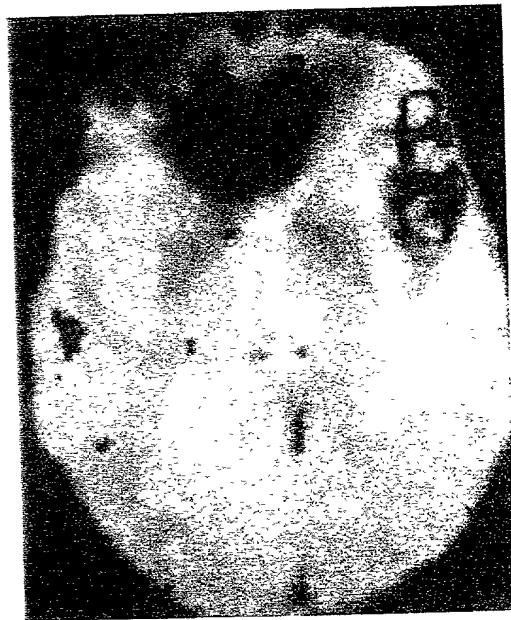

Fig. 35

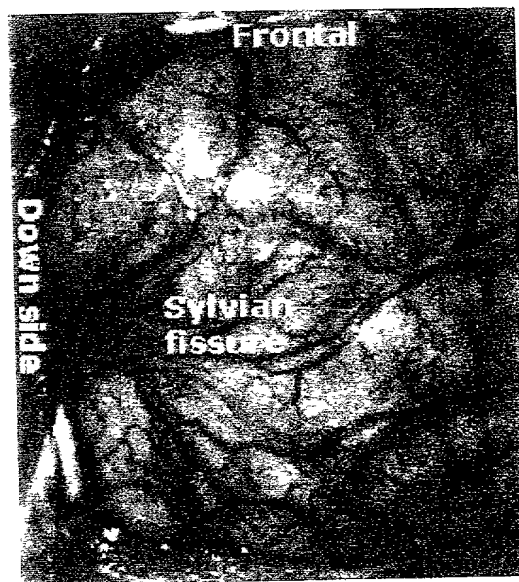

Fig. 36

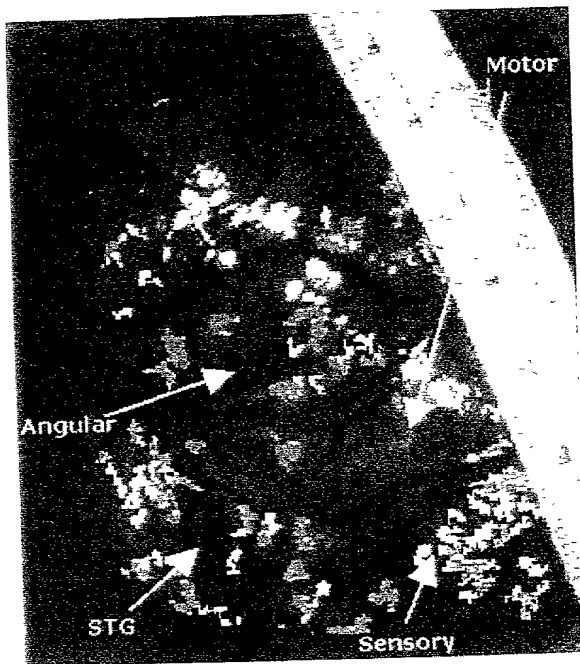

Fig. 37



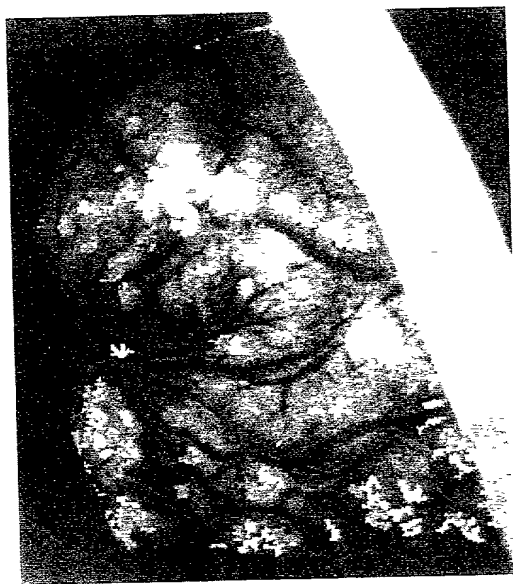

Fig. 38



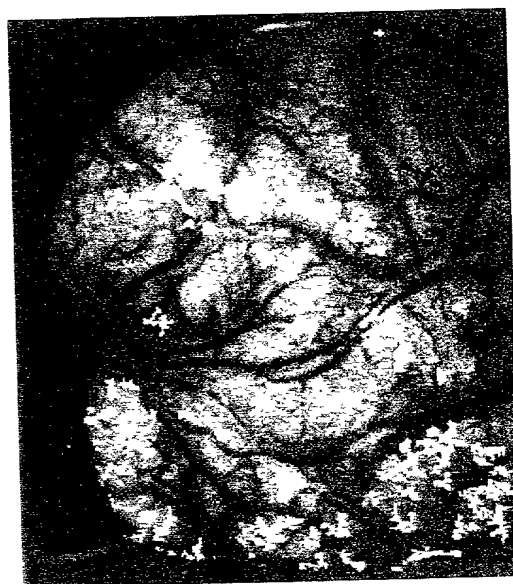

Fig. 39



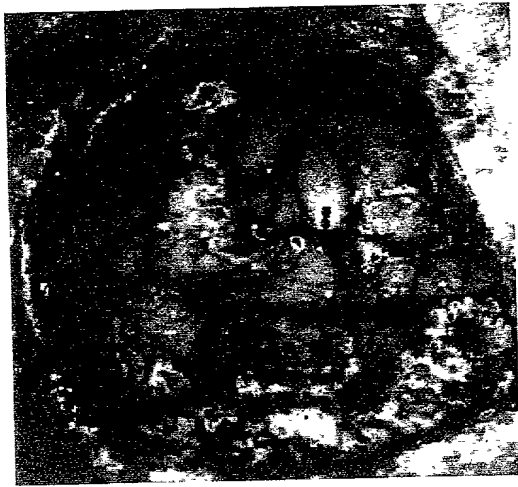

Fig. 40



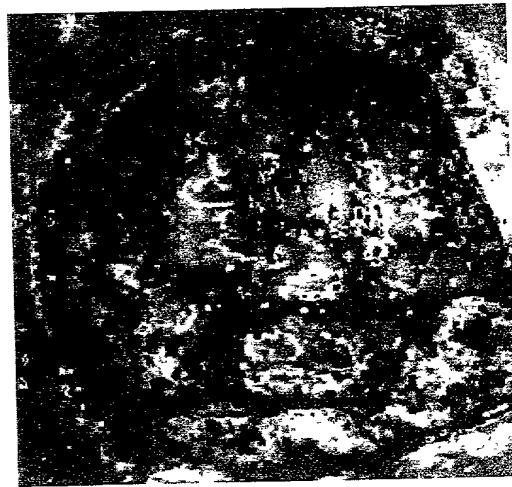

Fig. 41

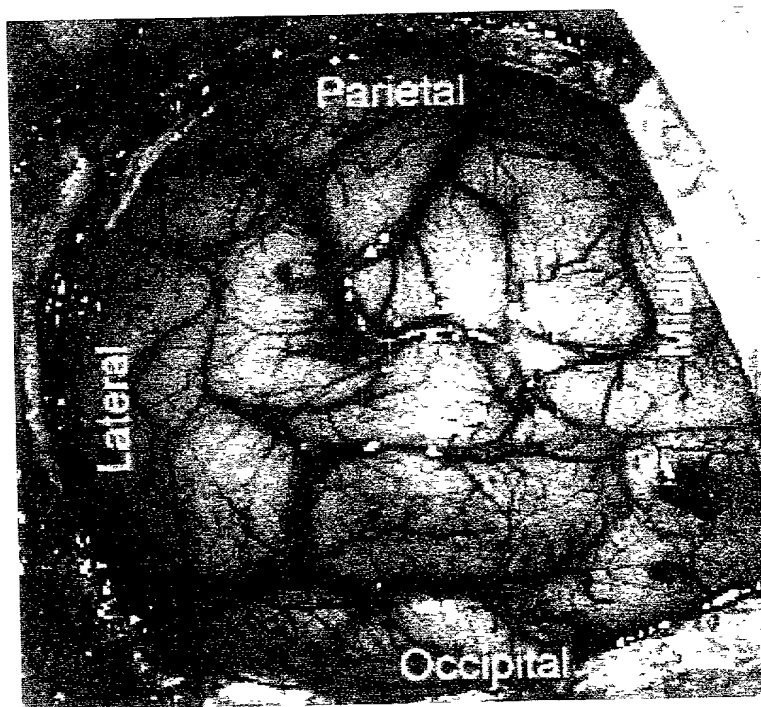

Fig. 42



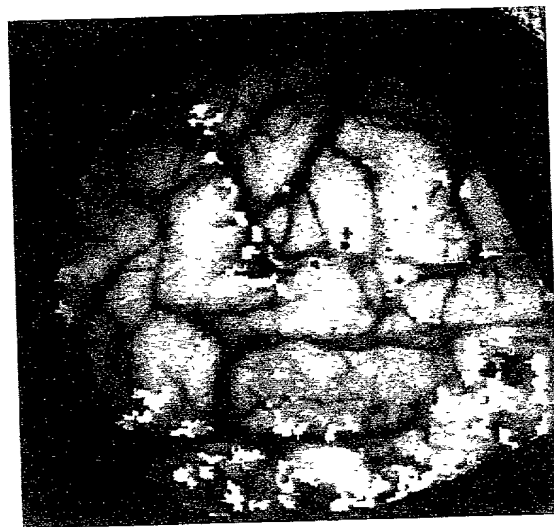

Fig. 43



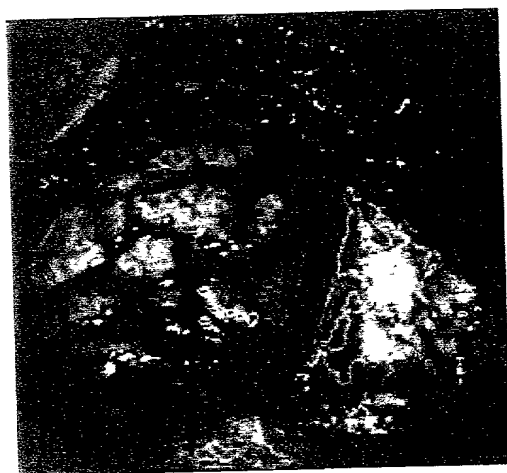

Fig. 44

Fig. 45





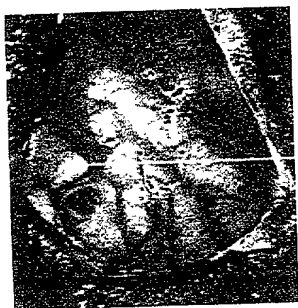

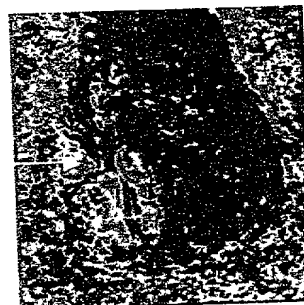

Fig. 47



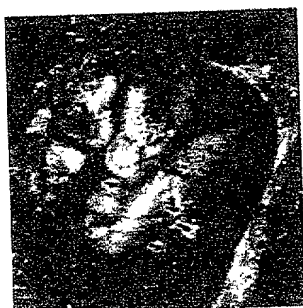

-



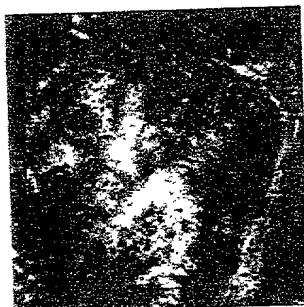

=



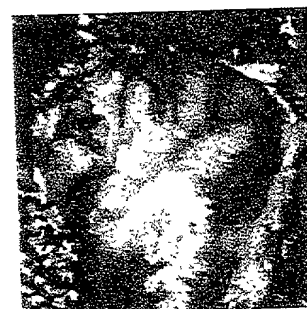

Fig. 48



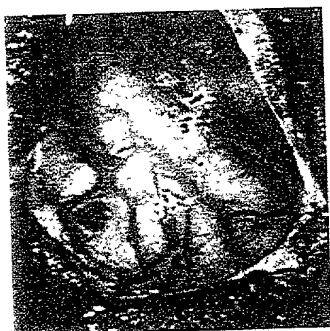

+



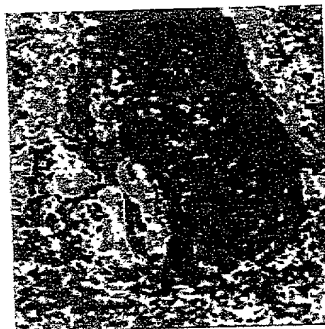

=



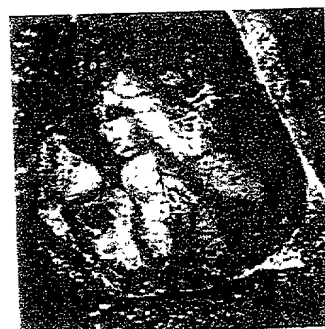

Fig. 49

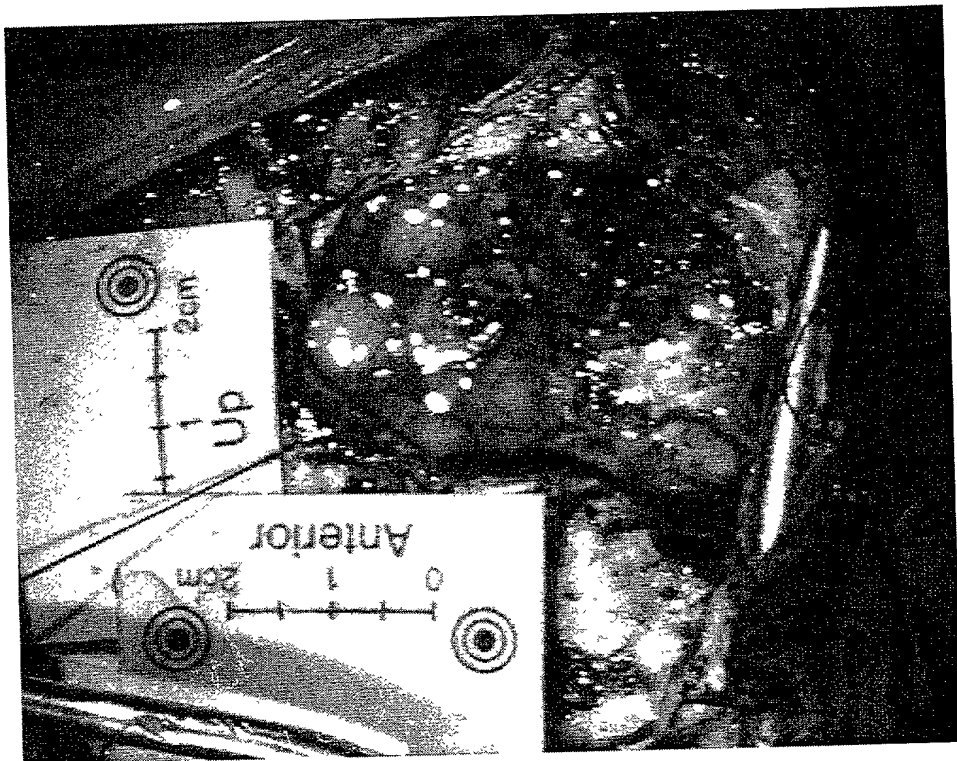

Fig. 50

Fig. 51a

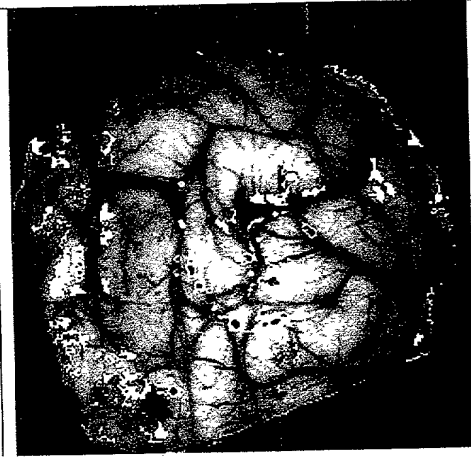

Fig. 51b



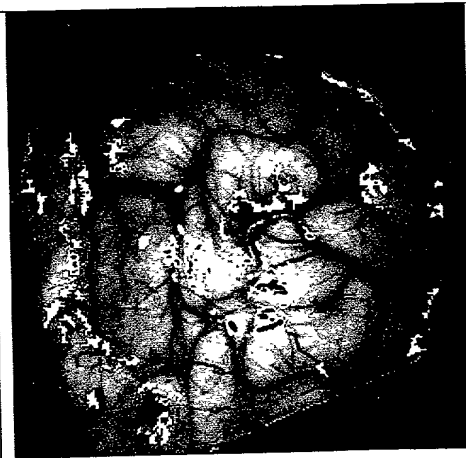

Fig. 51c

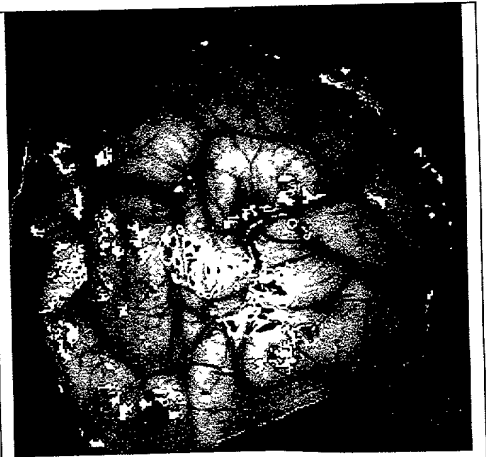

Fig. 51d



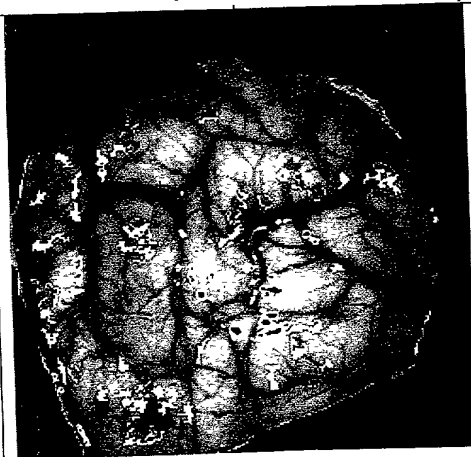

Fig. 51e

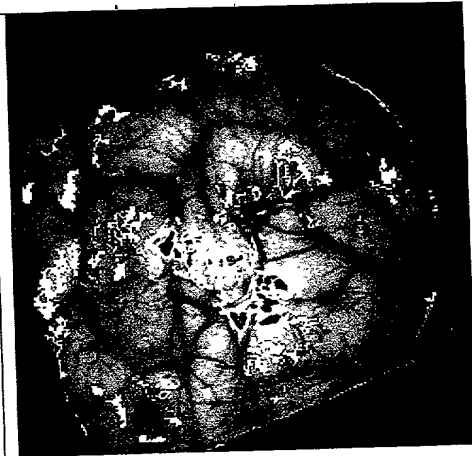

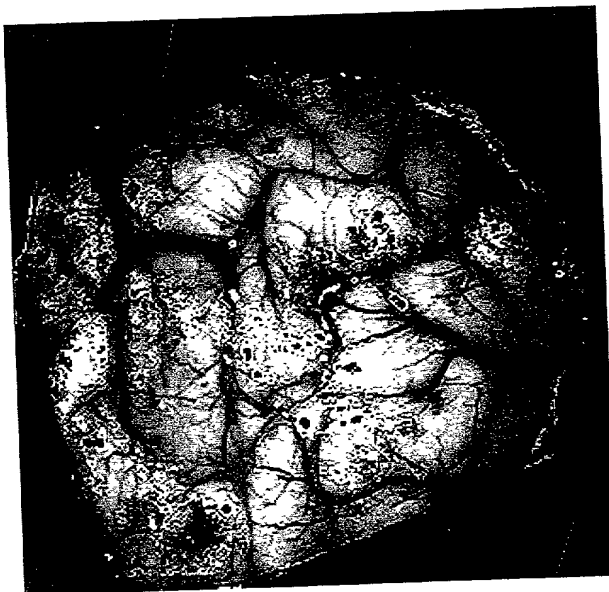

Fig. 52